Clinical Case Report

Incidentally detected right aortic arch with mirror image branching in a patient with rheumatic calcific mitral valve disease

KRISHNA KUMAR MOHANAN NAIR, SANJAY GANAPATHI, SONALI INAMDAR, ARUN GOPALAKRISHNAN, TIRUR RAMAN KAPILAMOORTHY, AJITKUMAR VALAPARAMBIL

ABSTRACT

An isolated right-sided aortic arch with no congenital heart disease is extremely rare. We report an adult woman with long-standing rheumatic heart disease causing severe calcific mitral stenosis, moderate mitral regurgitation and moderate pulmonary hypertension, for which she underwent mitral valve replacement and tricuspid annuloplasty. On preoperative work-up, she was detected to have a right-sided aortic arch with mirror image branching along with a ductal dimple. However, there were no associated congenital cardiac defects.

Natl Med J India 2018;31:22-3

INTRODUCTION

An incidentally detected isolated right-sided aortic arch (RAA) is usually associated with tetralogy of Fallot or truncus arteriosus. Its occurrence without congenital heart anomalies is rare.

THE CASE

A 50-year-old woman was diagnosed to have rheumatic heart disease with severe calcific mitral stenosis, moderate mitral regurgitation and moderate pulmonary artery hypertension on evaluation for progressively worsening dyspnoea on exertion. She was in atrial fibrillation. In view of her functional class 3 status, she was planned for mitral valve replacement (MVR) and had a diagnostic coronary angiography, which revealed RAA. The aortic root angiogram showed RAA with mirror image branching, proximal right descending thoracic aorta and ductal dimple (Fig. 1a and b). A subsequent cardiac CT scan confirmed the same findings (Fig. 1c and d).

Sree Chitra Tirunal Institute for Medical Sciences and Technology, Thiruvananthapuram 695011, Kerala, India

KRISHNA KUMAR MOHANAN NAIR, SANJAY GANAPATHI, SONALI INAMDAR, ARUN GOPALAKRISHNAN, AJITKUMAR VALAPARAMBIL Department of Cardiology

TIRUR RAMAN KAPILAMOORTHY Department of Imaging Sciences and Interventional Radiology

Correspondence to SANJAY GANAPATHI; drsanjayganesh@gmail.com, sanjay@sctimst.ac.in

© The National Medical Journal of India 2018

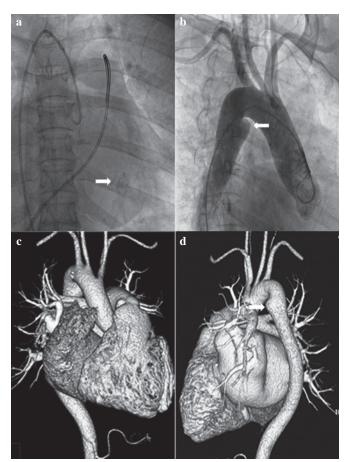

Fig 1. (a) Fluoroscopic image in anteroposterior view showing a pig tail catheter in the right descending thoracic aorta to right aortic arch to ascending aorta. An end-hole catheter is in the main pulmonary artery to left pulmonary artery. The arrow denotes the calcific mitral valve. (b) Fluoroscopic image in the right anterior oblique view of aortic root angiogram showing the right aortic arch with mirror image branching and ductal dimple (arrow). (c, d) CT reconstructed three-dimensional images showing the right aortic arch with mirror image branching and ductal dimple (arrow)

DISCUSSION

From an embryological viewpoint, the development of the aorta and its branches starts between the 4th and 7th weeks of gestation from five pairs of pharyngeal arch arteries in an asymmetrical manner. Evolution of the aortic arch and its branches occurs as a result of asymmetric involution and persistence of specific embryological arch structures, and congenital malformations of the aortic arch arise from disorders in the formation of the primitive double aortic arch. Anomalies of great vessels are incidental findings as they are usually asymptomatic. RAA is a relatively uncommon anomaly, occurring in approximately 0.05% of the population. RAA has been classified into three types according to the branching pattern of the arch vessels: an RAA with an aberrant left subclavian artery (LSA), an RAA with mirror image branching and an RAA with isolation of the LSA. An RAA with mirror image branching is uncommon. The left innominate

artery is the first branch arising from the arch, which is followed by the right carotid artery and right subclavian arteries. This anomaly is usually associated with cyanotic congenital heart disease, especially tetralogy of Fallot and truncus arteriosus.

An RAA associated with vascular rings is invariably completed by a patent ductus arteriosus or ligamentum arteriosus. ⁴ An RAA with aberrant LSA and a left patent ductus arteriosus is the most common RAA-type vascular ring. When an RAA with mirror image branching forms a vascular ring, it is usually associated with a ductus arteriosus from the descending aorta. If the ductus is closed, it forms the ductal dimple.

Our patient was an adult woman with long-standing rheumatic heart disease causing calcific mitral stenosis and was incidentally detected to have an RAA with mirror image branching and ductal dimple. No associated congenital cardiac defects were found at the time of evaluation. Aortic cannulation during open-heart surgery generally should not cause a problem since the cannulation is done in the ascending aorta. She successfully underwent MVR

with partial posterior mitral leaflet preservation with tricuspid annuloplasty without any complications. We believe this is the first report of an adult with rheumatic mitral stenosis and an incidentally detected RAA with mirror image branching and ductal dimple with no congenital cardiac defects.

Conflicts of interest. None declared

REFERENCES

- 1 Schlesinger AE, Krishnamurthy R, Sena LM, Guillerman RP, Chung T, DiBardino DJ, et al. Incomplete double aortic arch with atresia of the distal left arch: Distinctive imaging appearance. AJR Am J Roentgenol 2005;184:1634–9.
- 2 Cinà CS, Althani H, Pasenau J, Abouzahr L. Kommerell's diverticulum and rightsided aortic arch: A cohort study and review of the literature. J Vasc Surg 2004;39: 131–9
- 3 Stewart JR, Kincaid OW, Edwards JE. An atlas of vascular rings and related malformations of the aortic arch system. Illinois: Springfield; 1964:12–131.
- 4 Allen HD, Shaddy RE, Penny DJ, Cetta F, Feltes TF. Moss and Adams' heart disease in infants, children and adolescents: Including the fetus and young adult. 9th ed. Philadelphia: Wolters Kluwer; 2016.

Attention Subscribers

The subscriptions for The National Medical Journal of India are being serviced from the following address:

The Subscription Department

The National Medical Journal of India

All India Institute of Medical Sciences

Ansari Nagar

New Delhi 110029

The subscription rates of the journal from 1 January 2018 will be as follows:

	One year	Two years	Three years	Five years
Indian	₹800	₹1500	₹2200	₹3600
Overseas	US\$ 100	US\$ 180	US\$ 270	US\$ 450

Personal subscriptions paid from personal funds are available at 50% discounted rates.

Please send all requests for renewals and new subscriptions along with the payment to the above address. Cheques/demand drafts should be made payable to **The National Medical Journal of India**. Please add ₹75 for outstation cheques.

If you wish to receive the Journal by registered post, please add ₹90 per annum to the total payment and make the request at the time of subscribing.